Monkey R. (8 MRI sessions)

Anodal electrode (prefrontal)





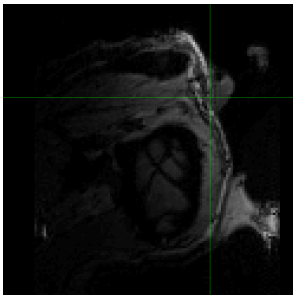

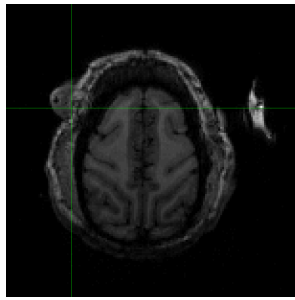

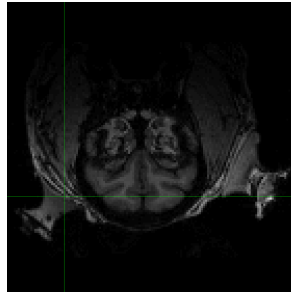

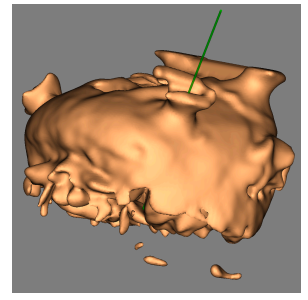

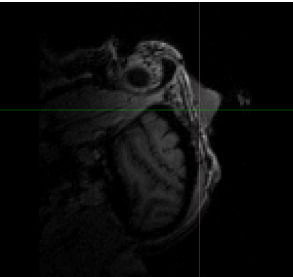

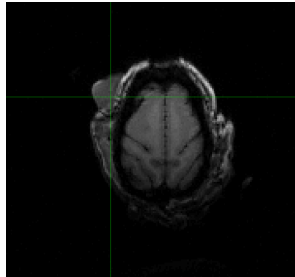

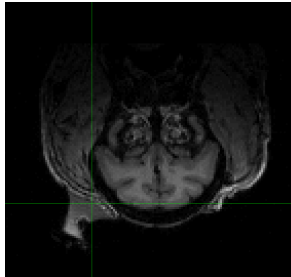

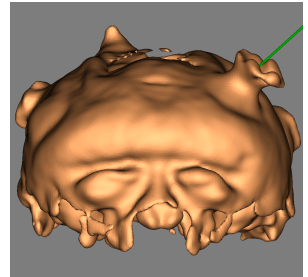

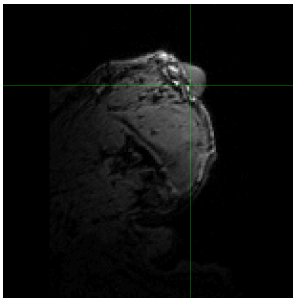

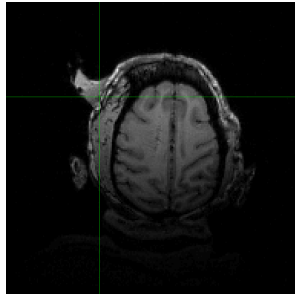

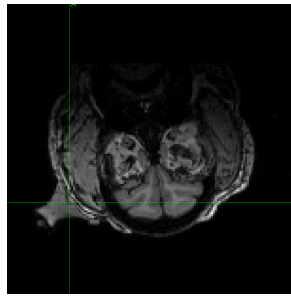

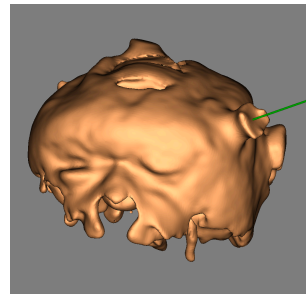

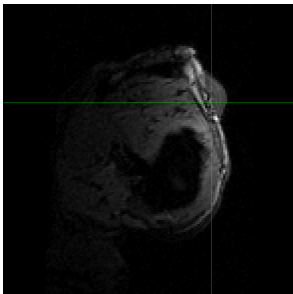

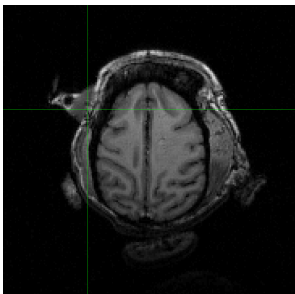

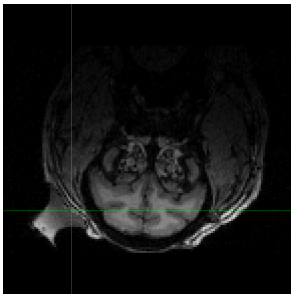

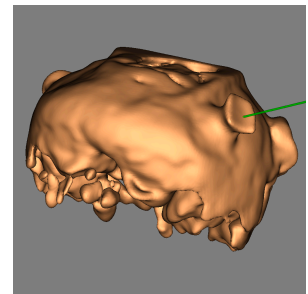

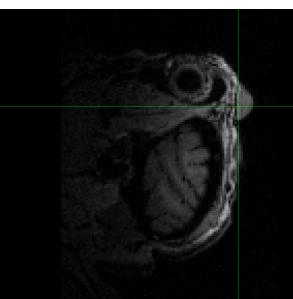

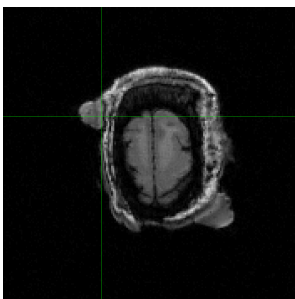

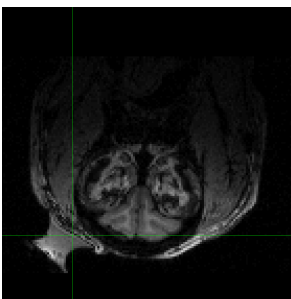

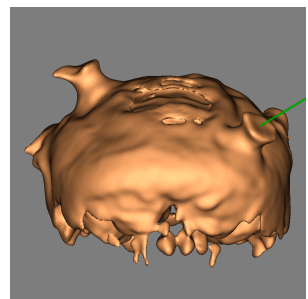

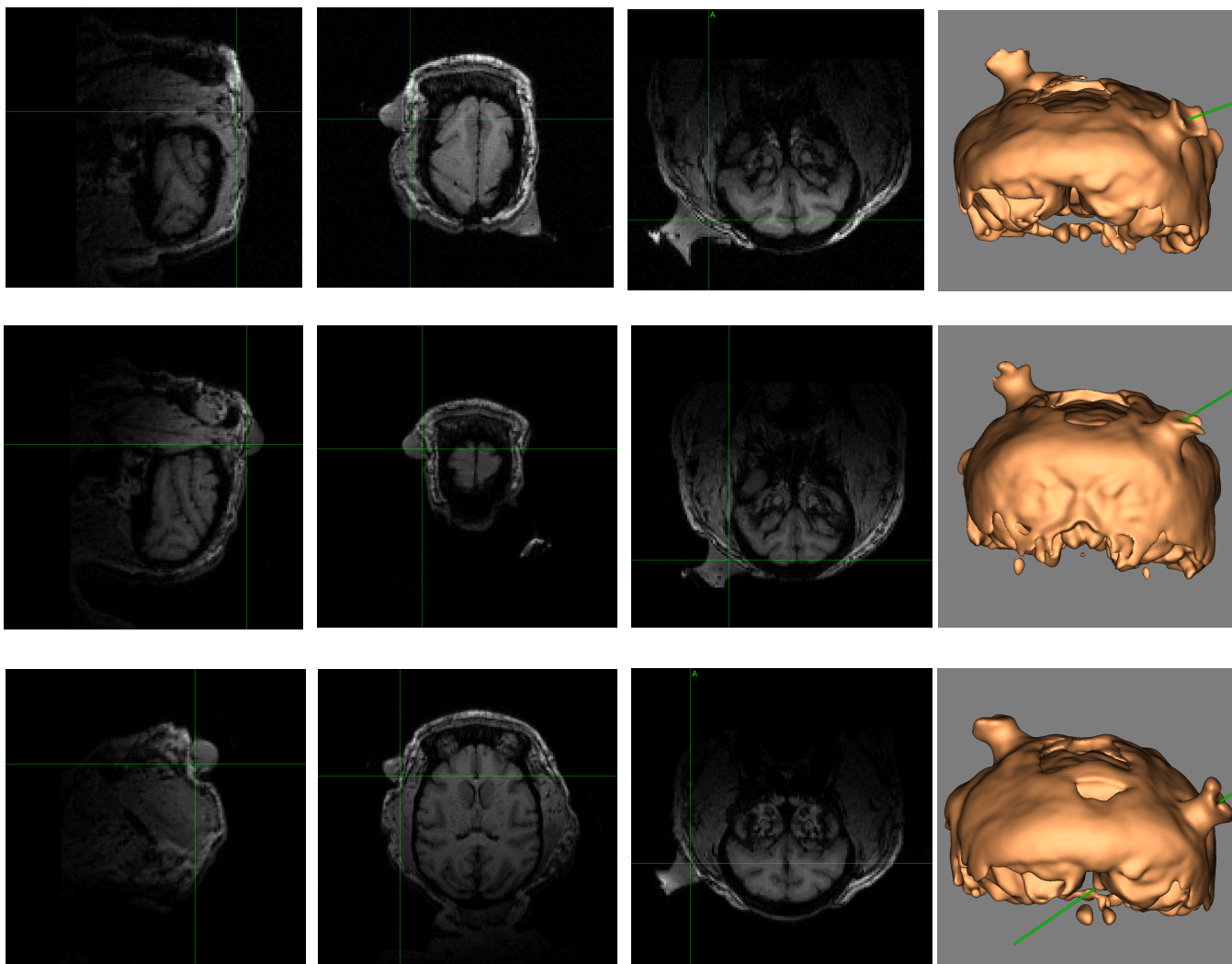

Cathodal electrode (occipital)



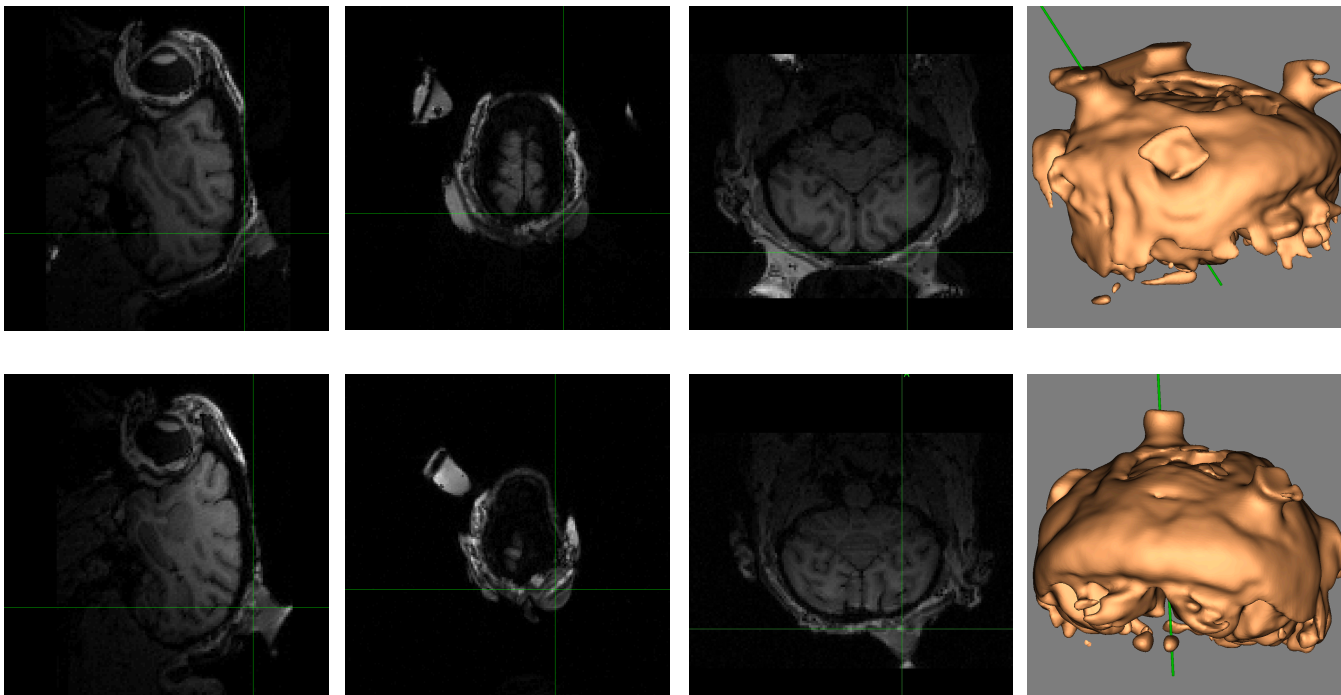

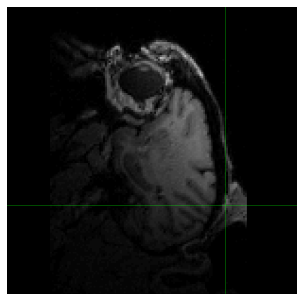

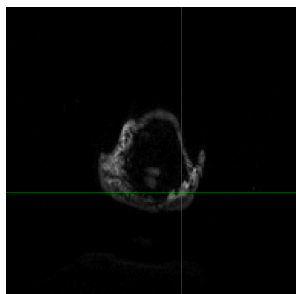

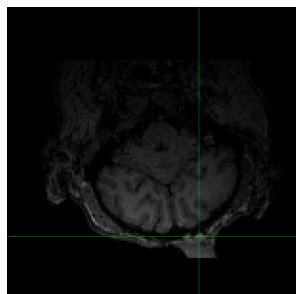

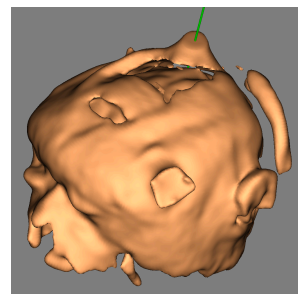

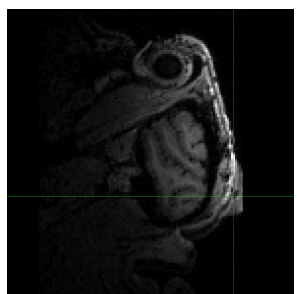

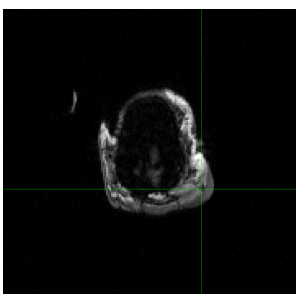

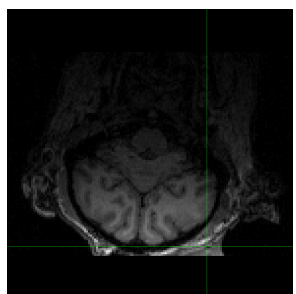

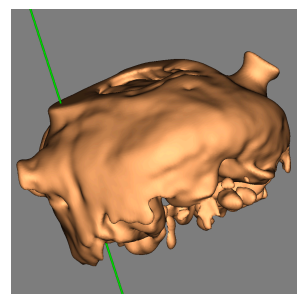

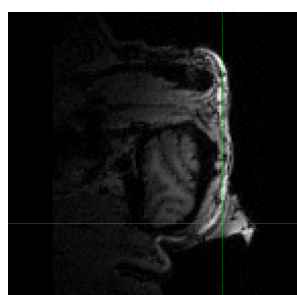

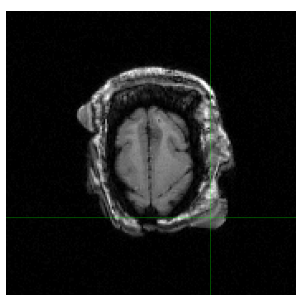

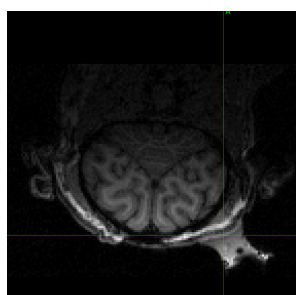

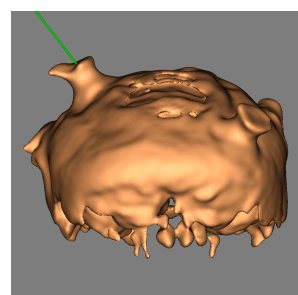

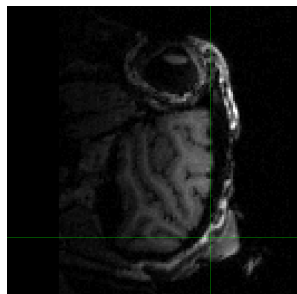

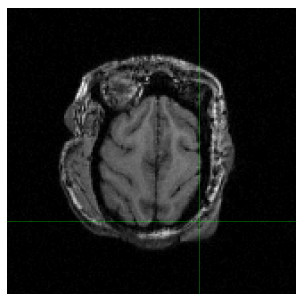

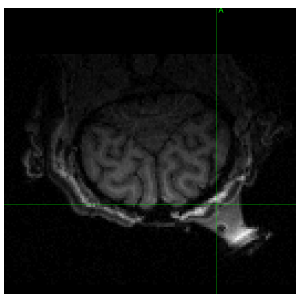

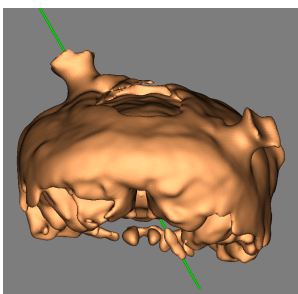

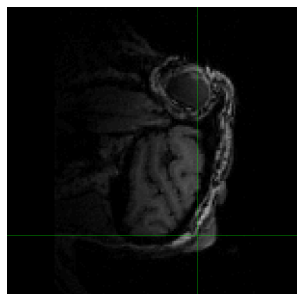

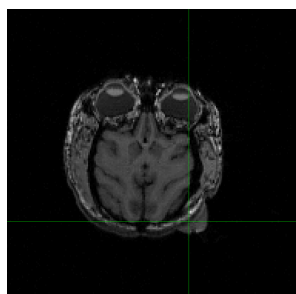

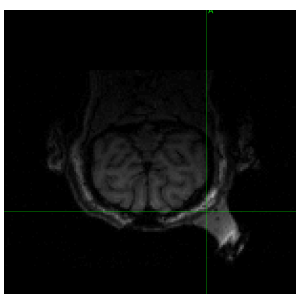

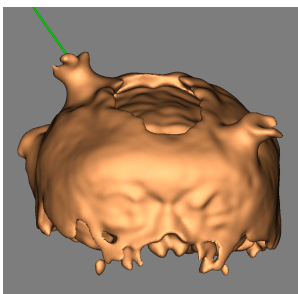

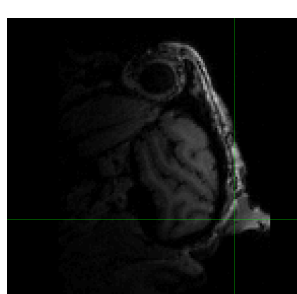

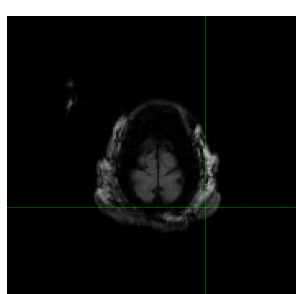

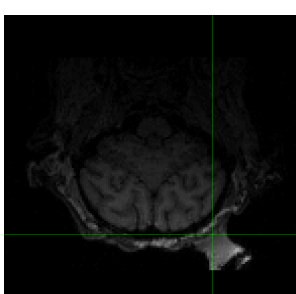

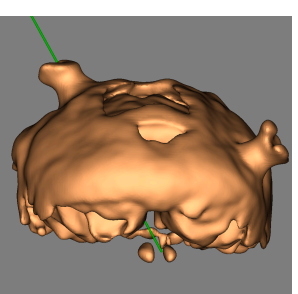

Monkey N. (2 MRI sessions)

Anodal electrode (prefrontal)

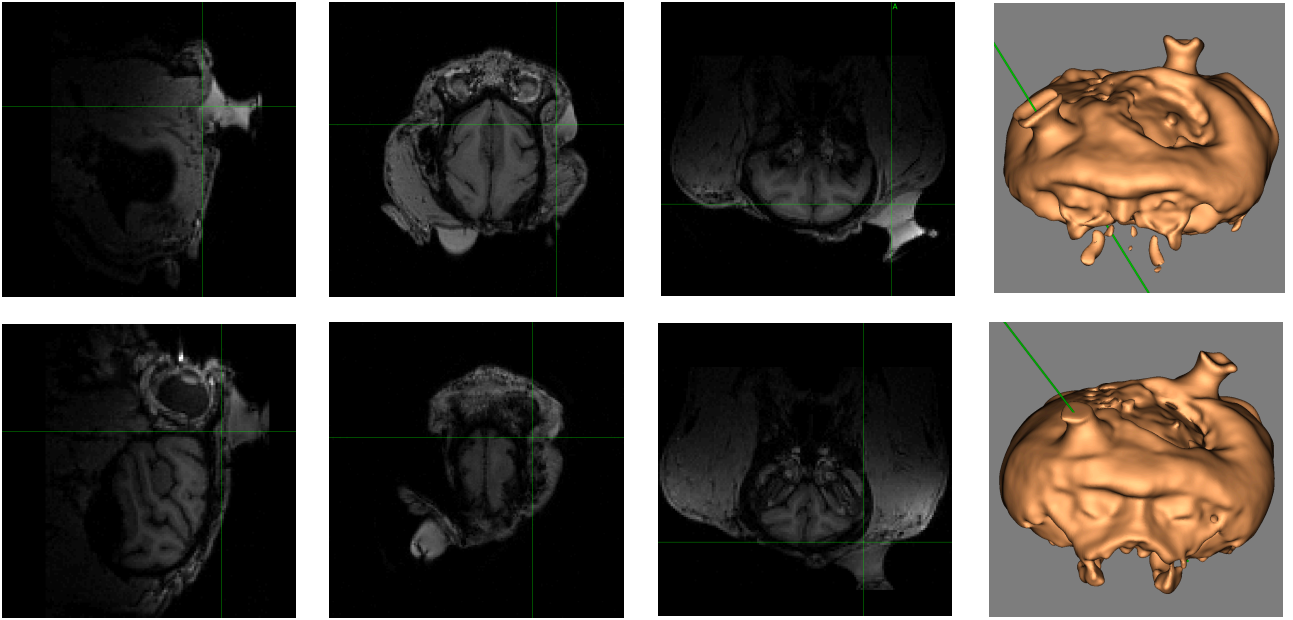

Cathodal electrode (occipital)

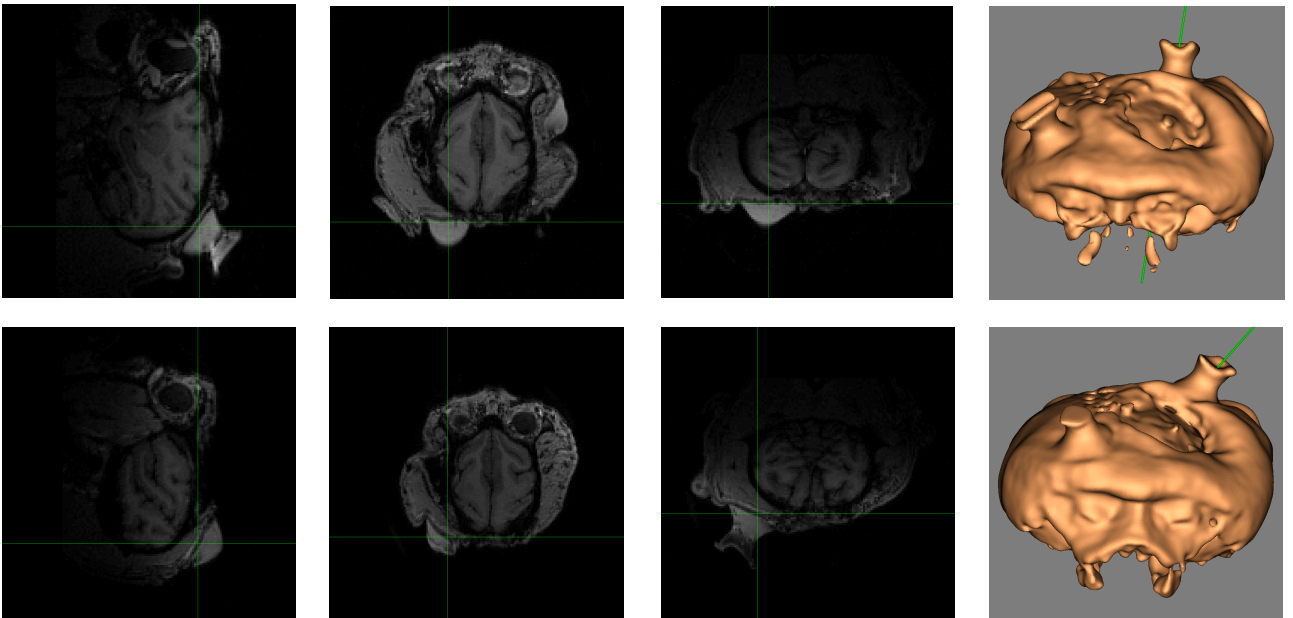

Monkey J. (16 MRI sessions)

Anodal electrode (prefrontal)



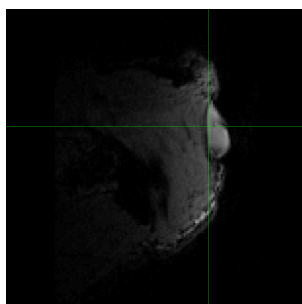

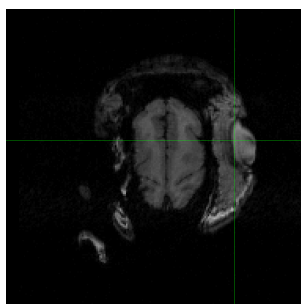

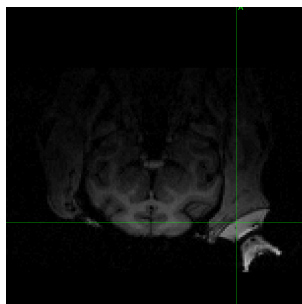

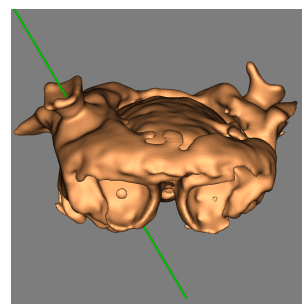

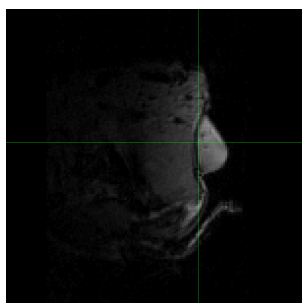

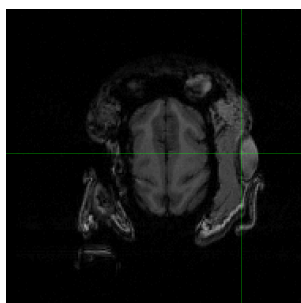

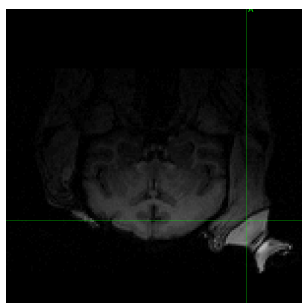

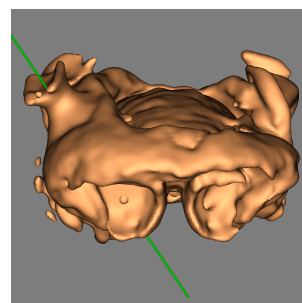

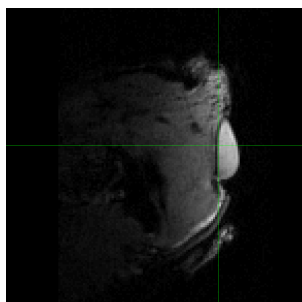

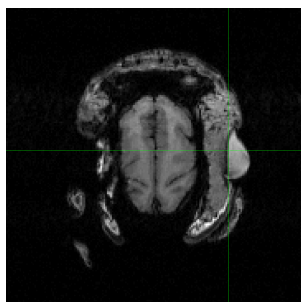

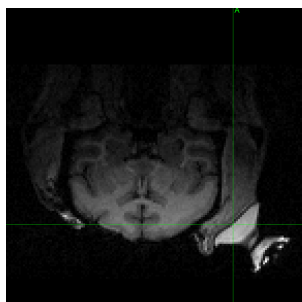

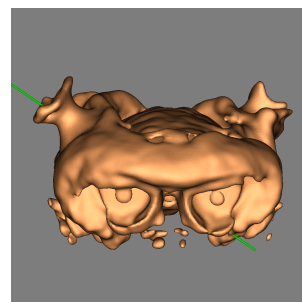

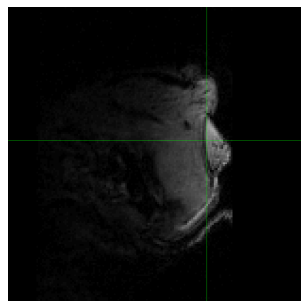

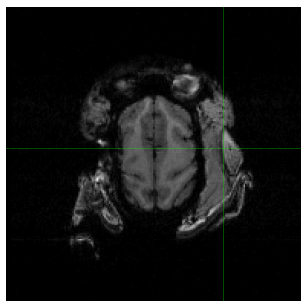

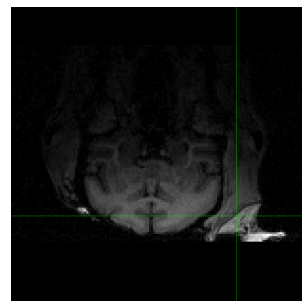

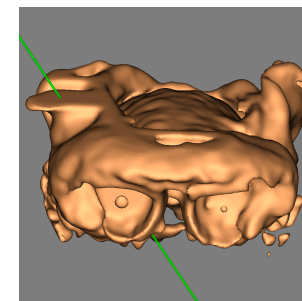

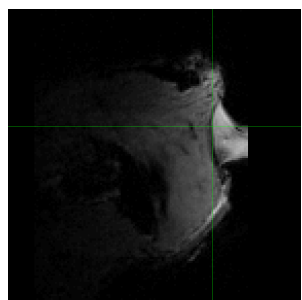

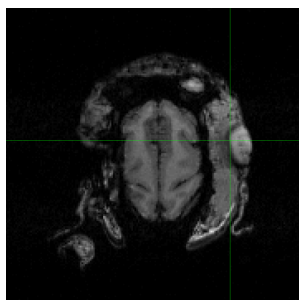

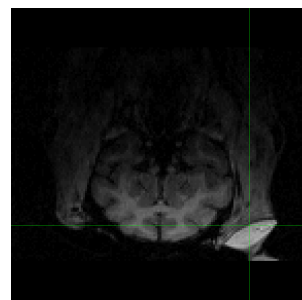

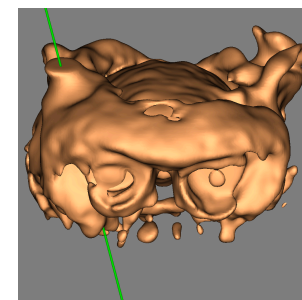

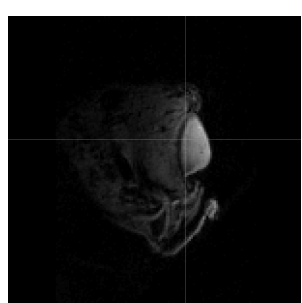

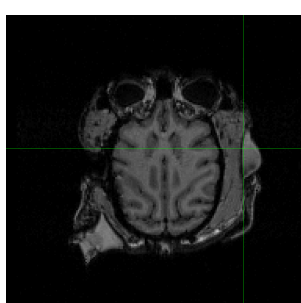

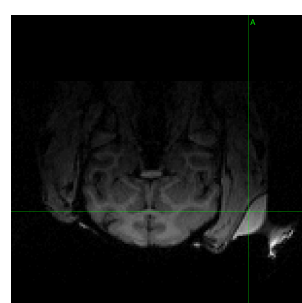

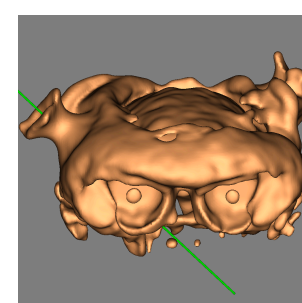

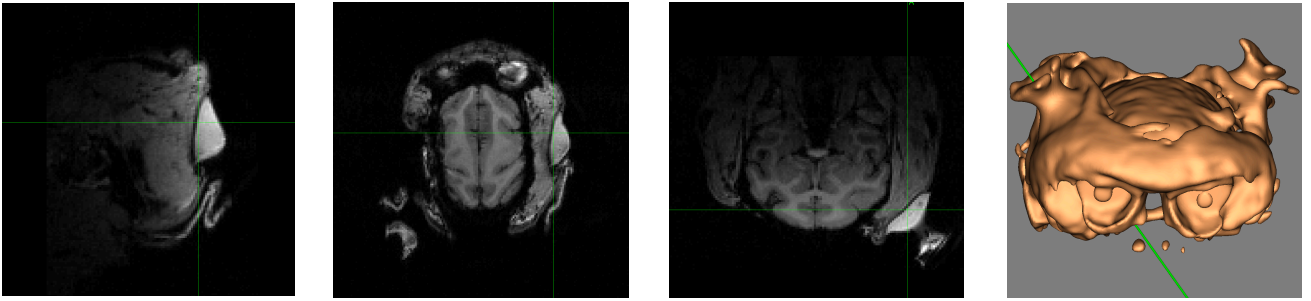

Cathodal electrode (prefrontal)



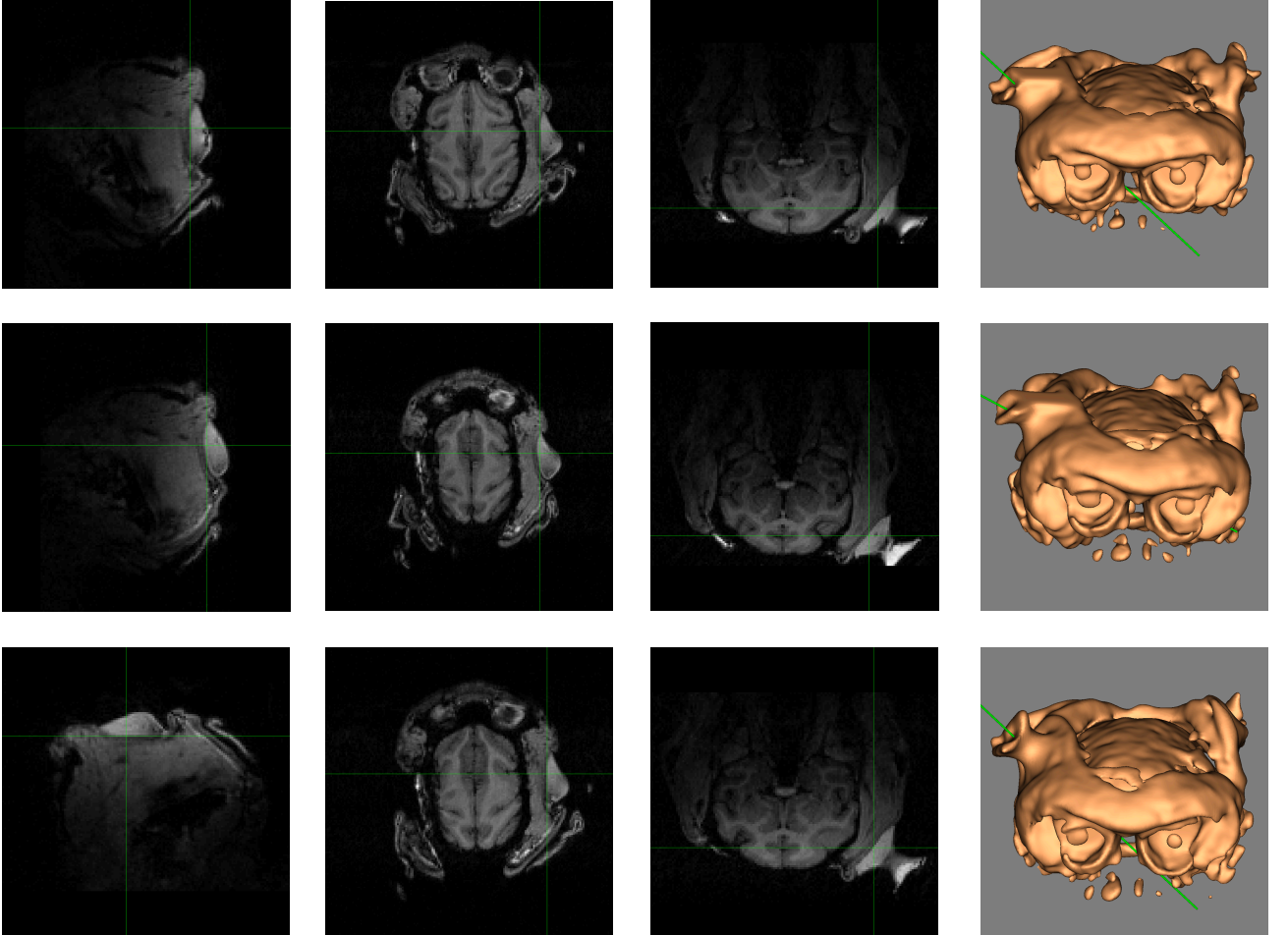

Cathodal electrode (occipital)





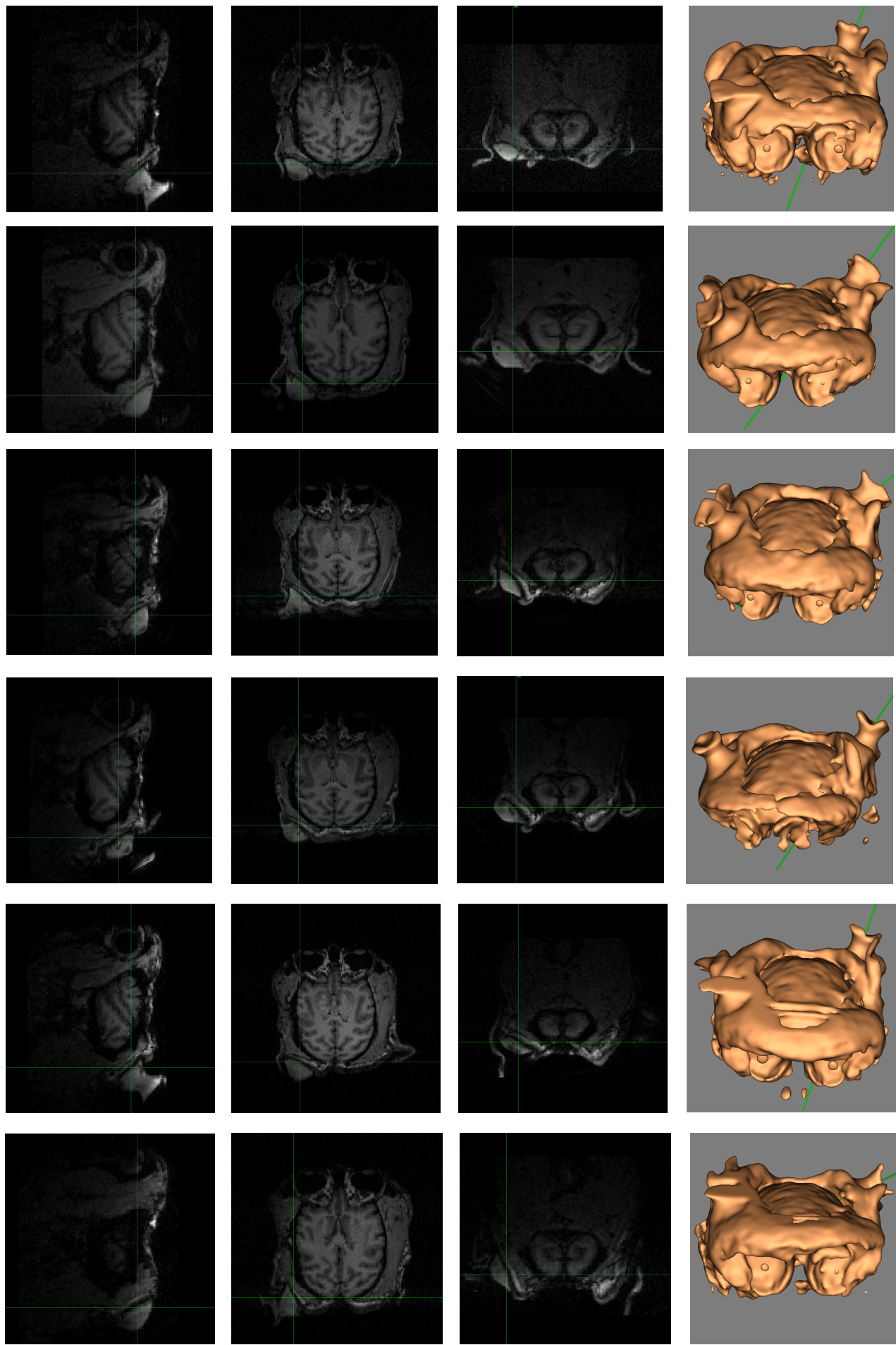

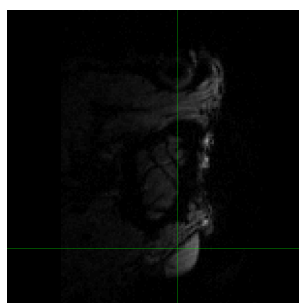

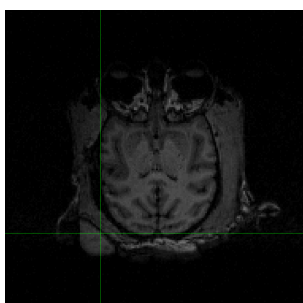

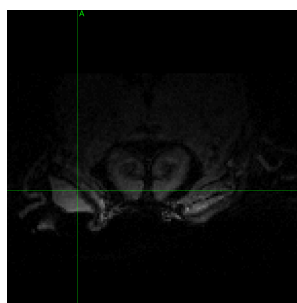

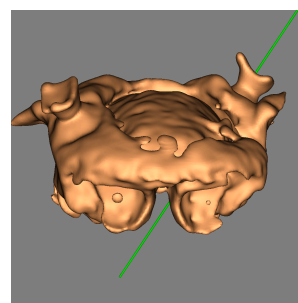

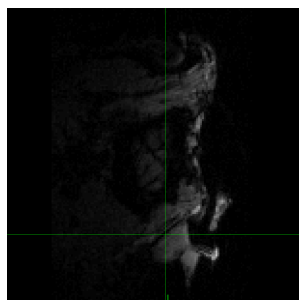

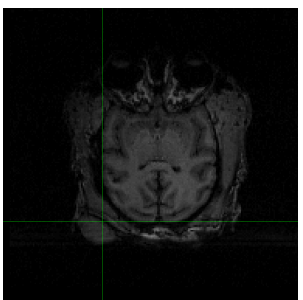

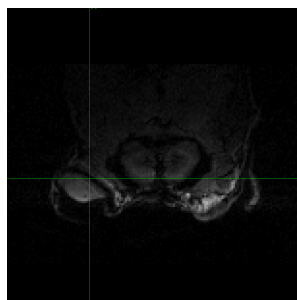

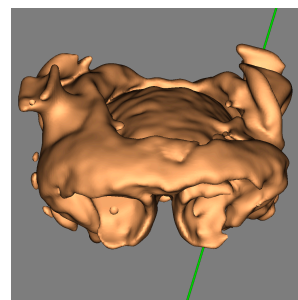

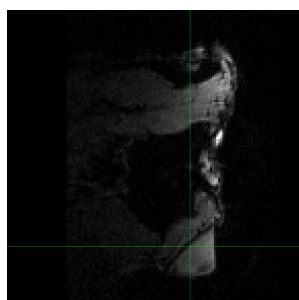

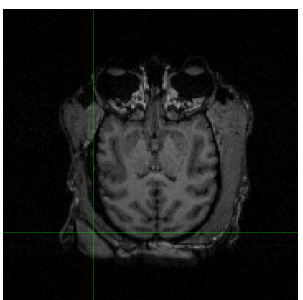

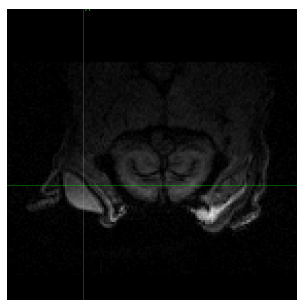

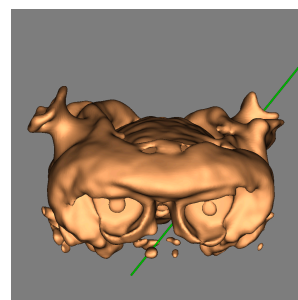

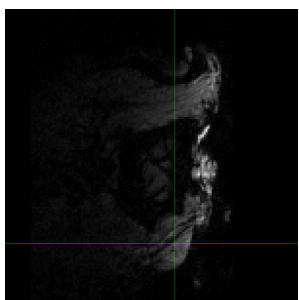

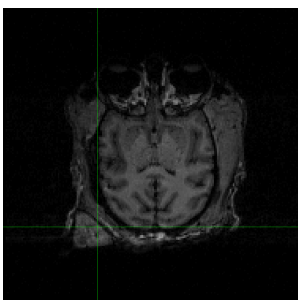

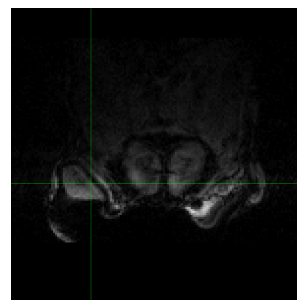

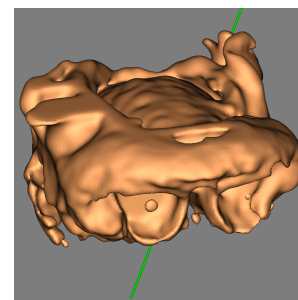

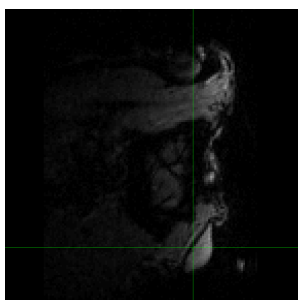

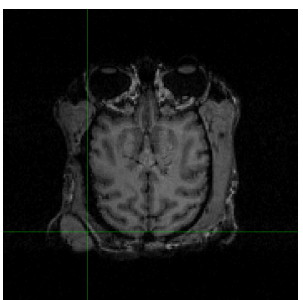

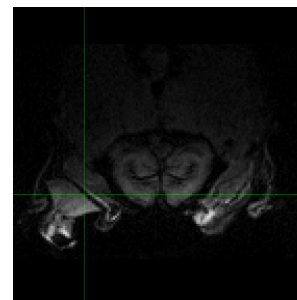

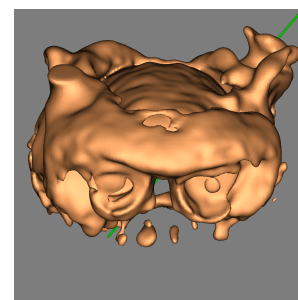

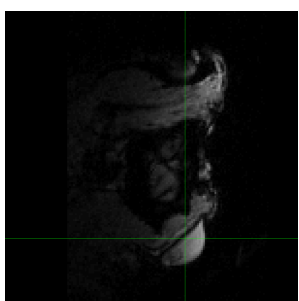

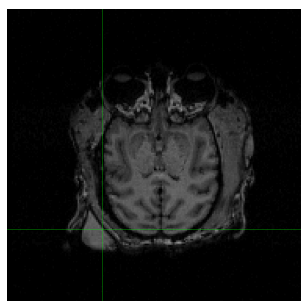

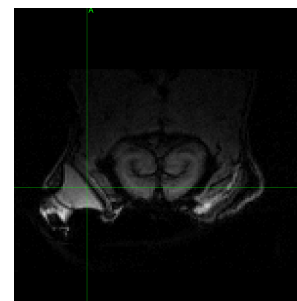

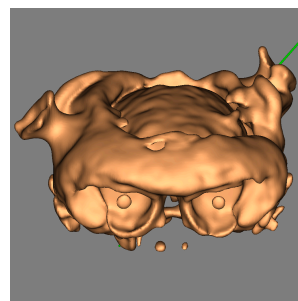

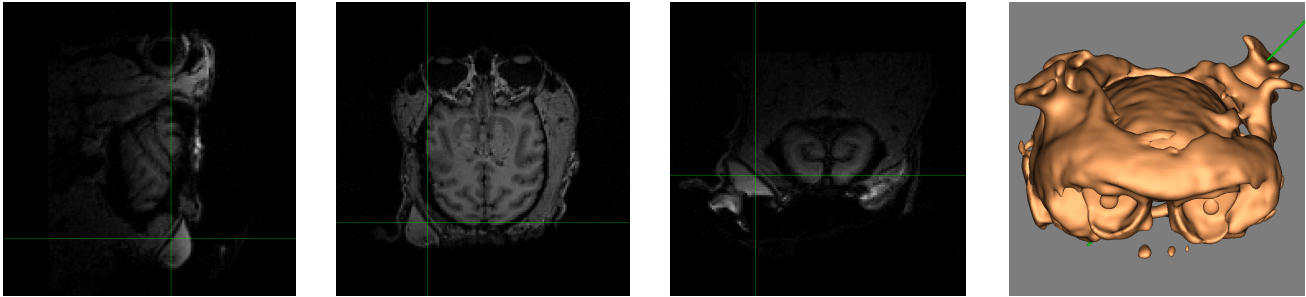

Anodal electrode (occipital)



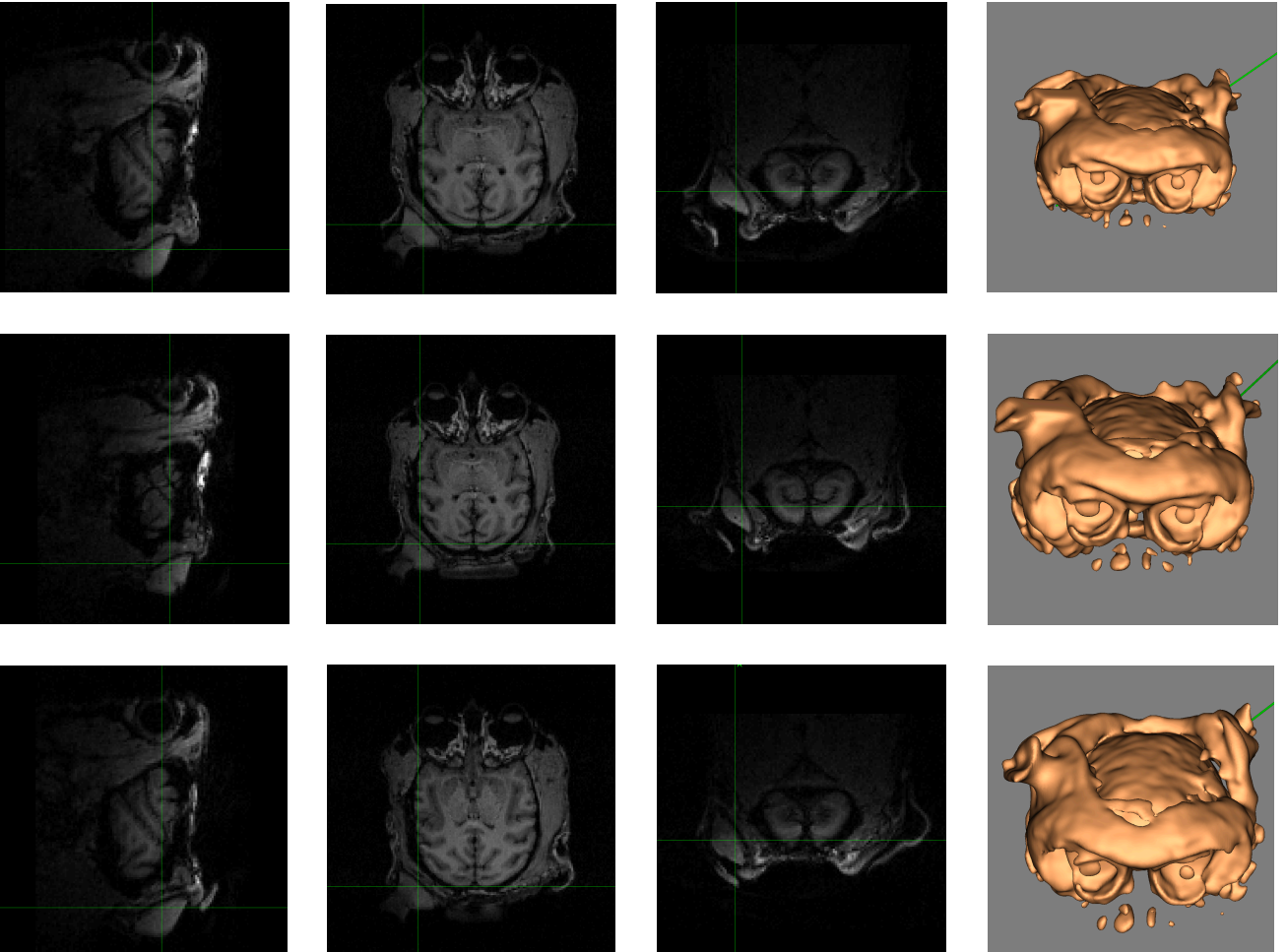

Monkey Y. (14 MRI sessions)

Anodal electrode (prefrontal)

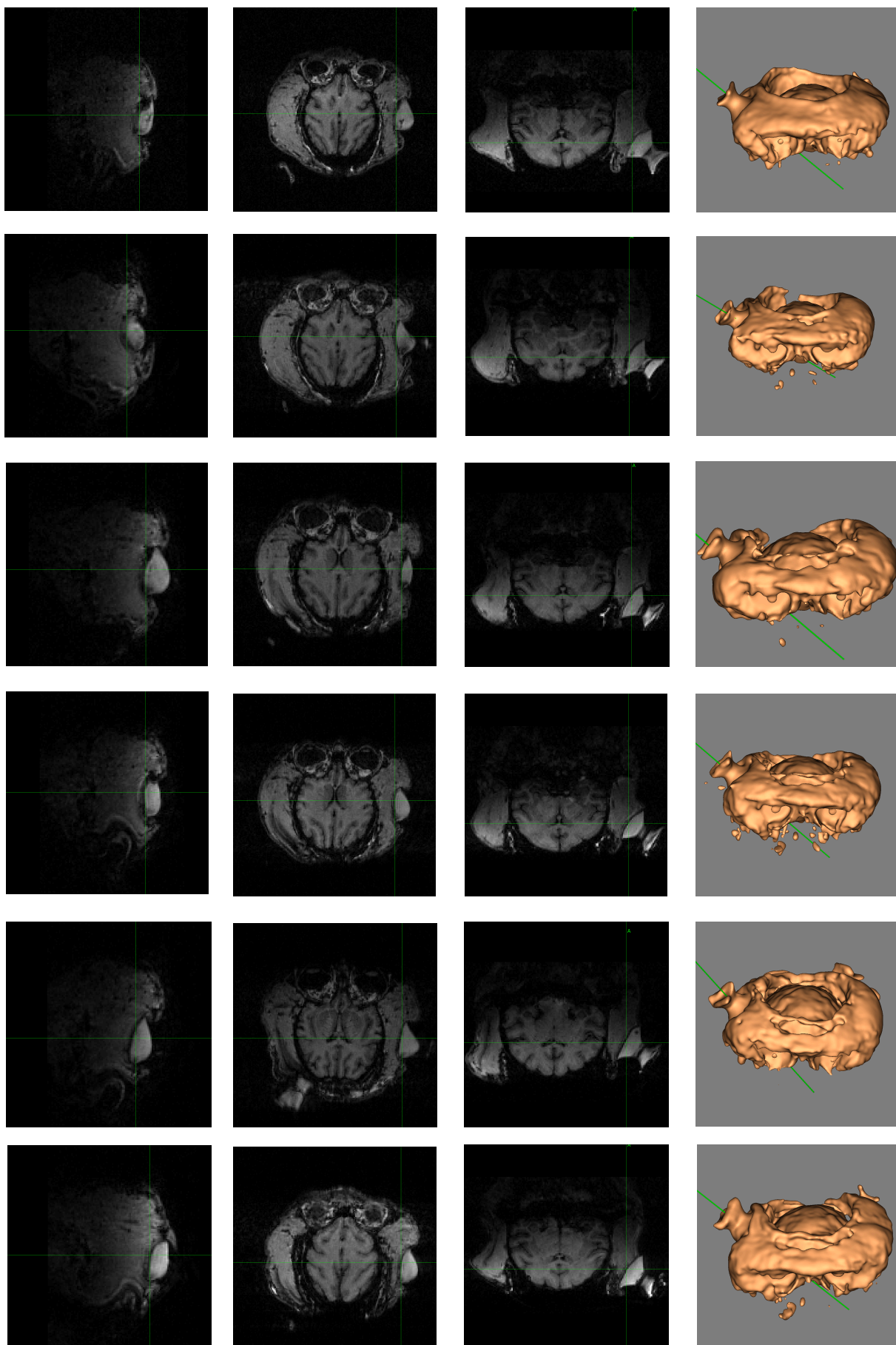

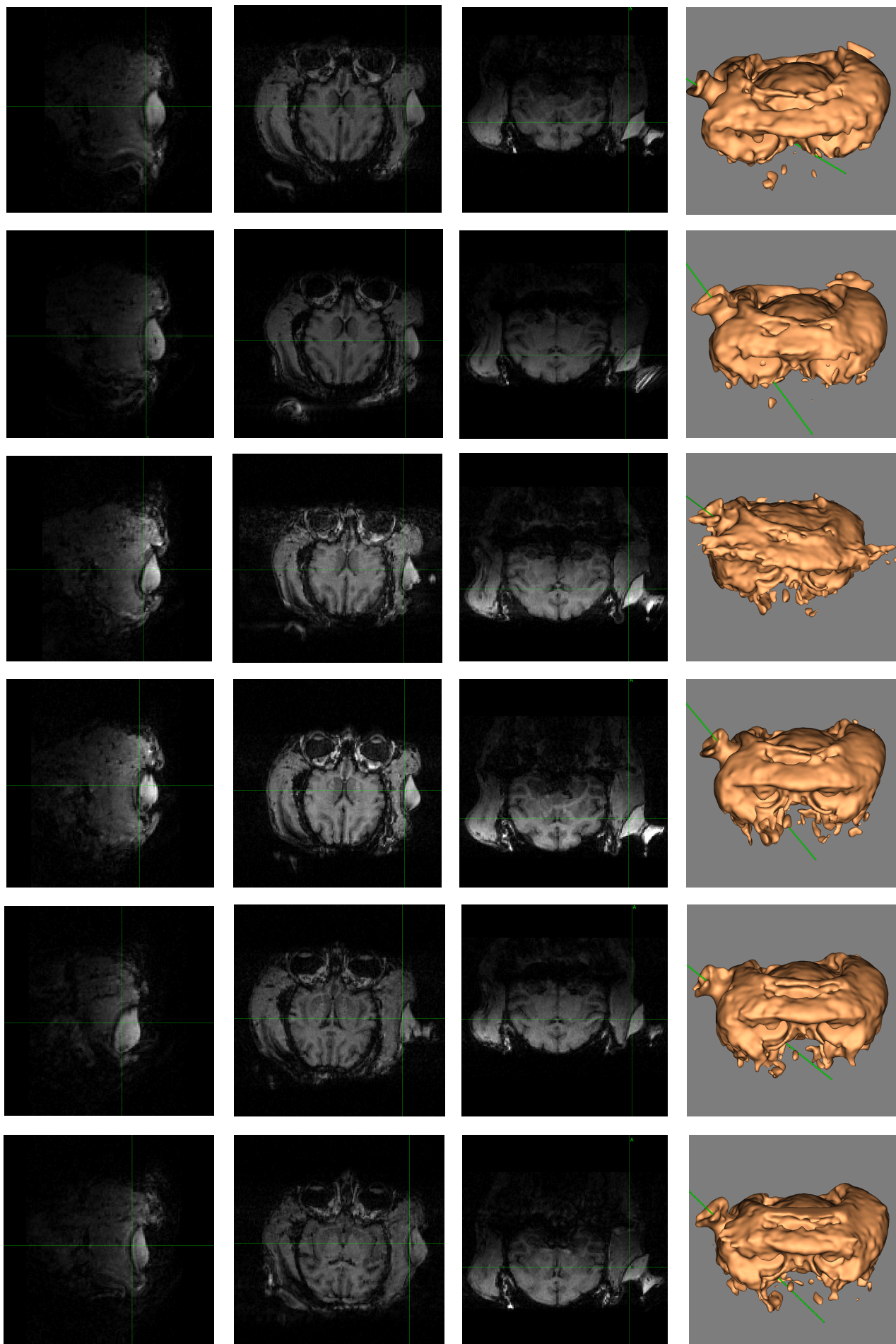

Cathodal electrode (prefrontal)



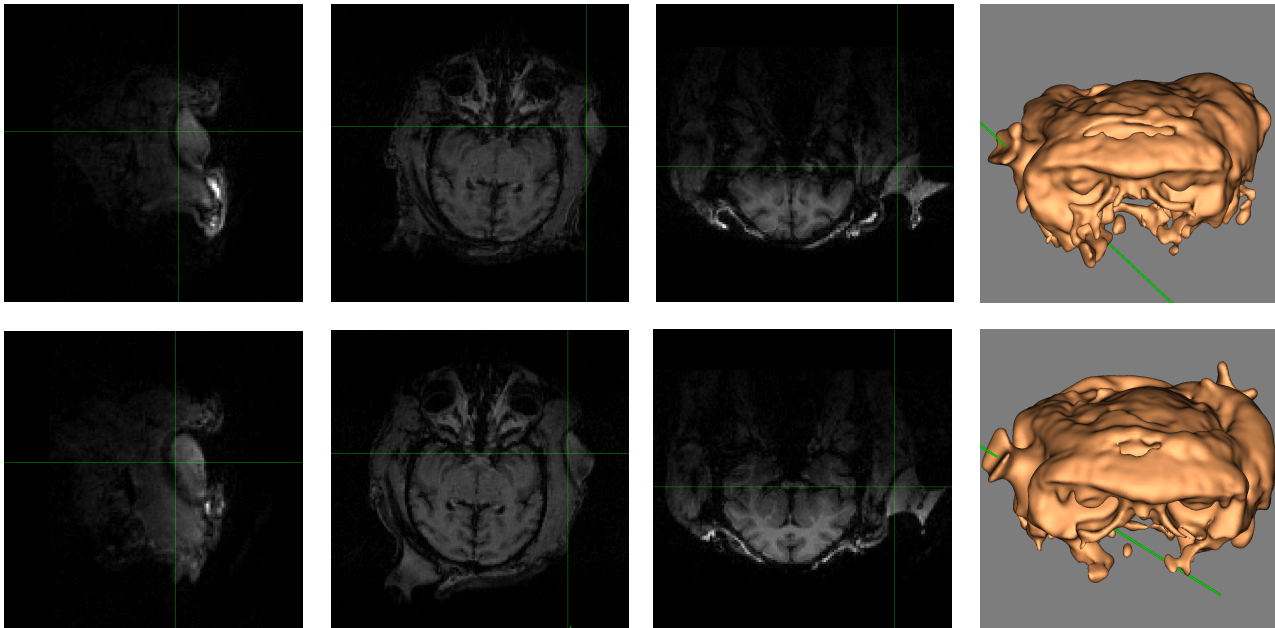

Cathodal electrode (occipital)







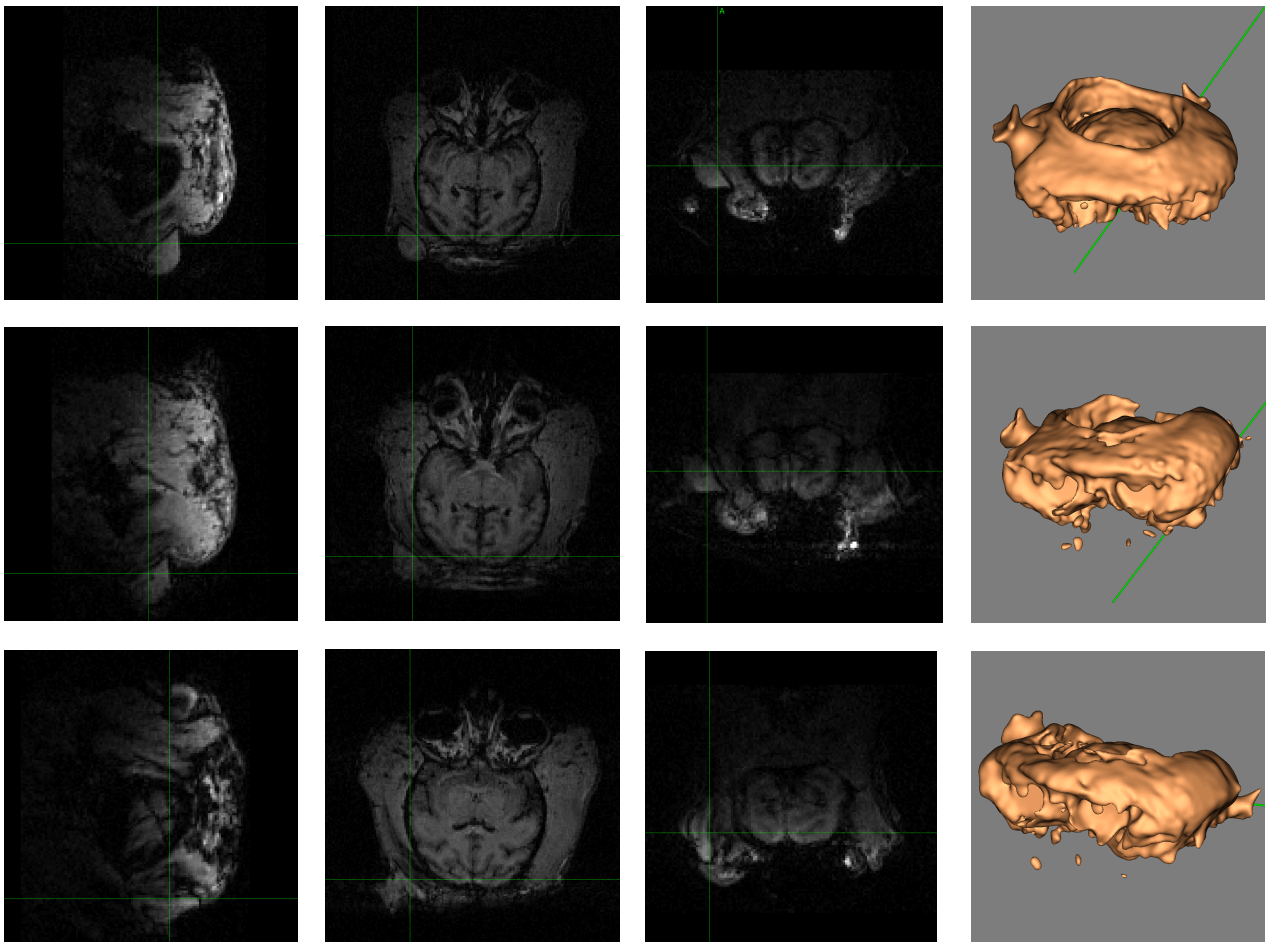

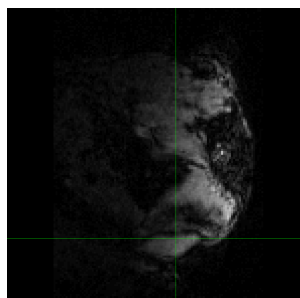

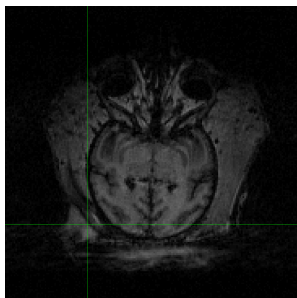

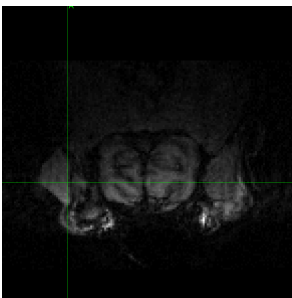

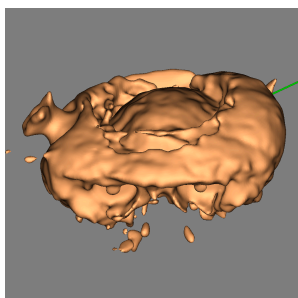

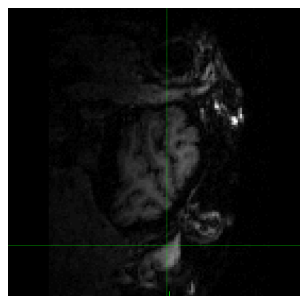

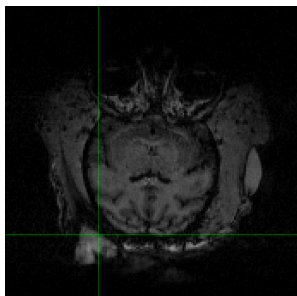

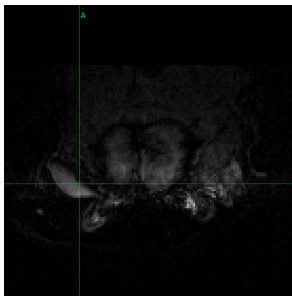

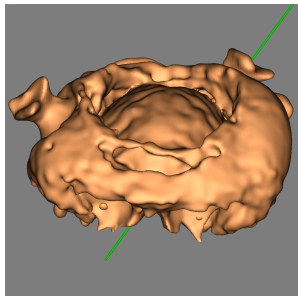

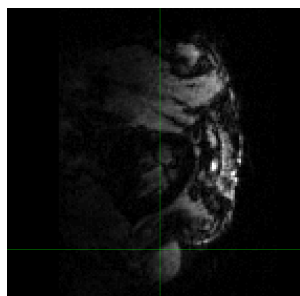

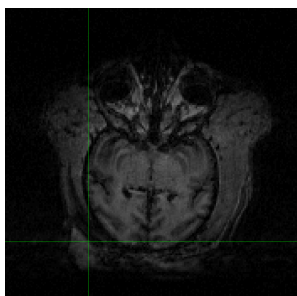

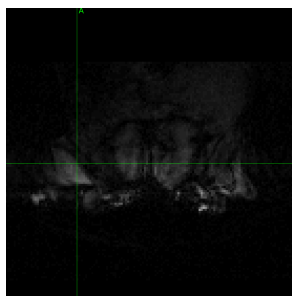

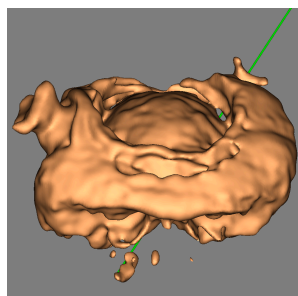

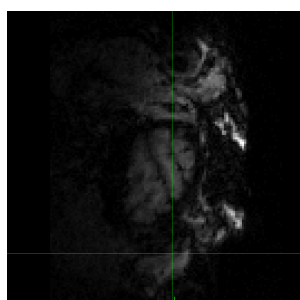

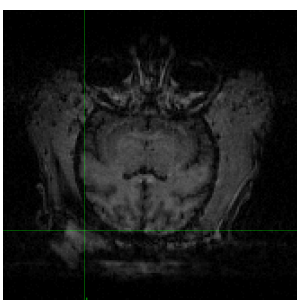

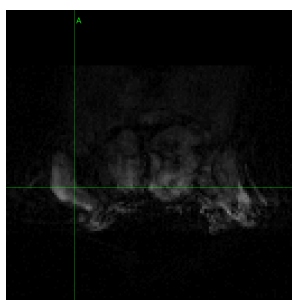

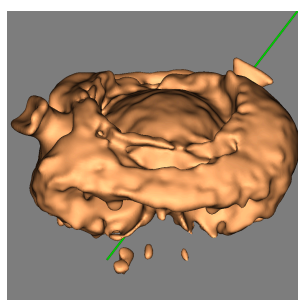

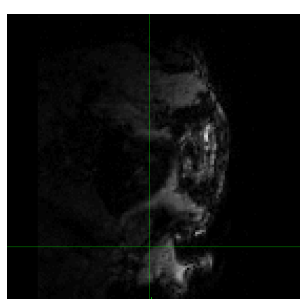

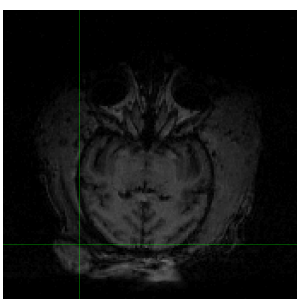

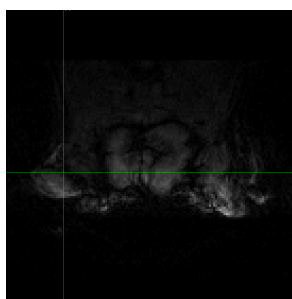

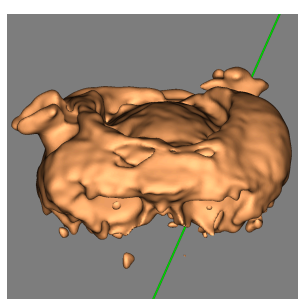

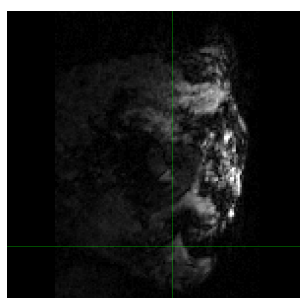

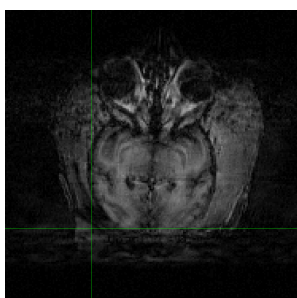

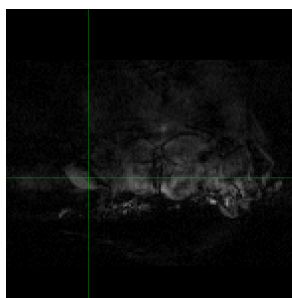

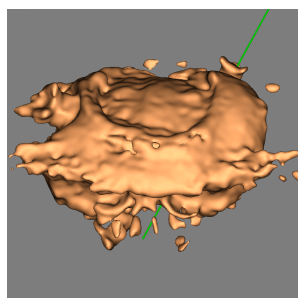

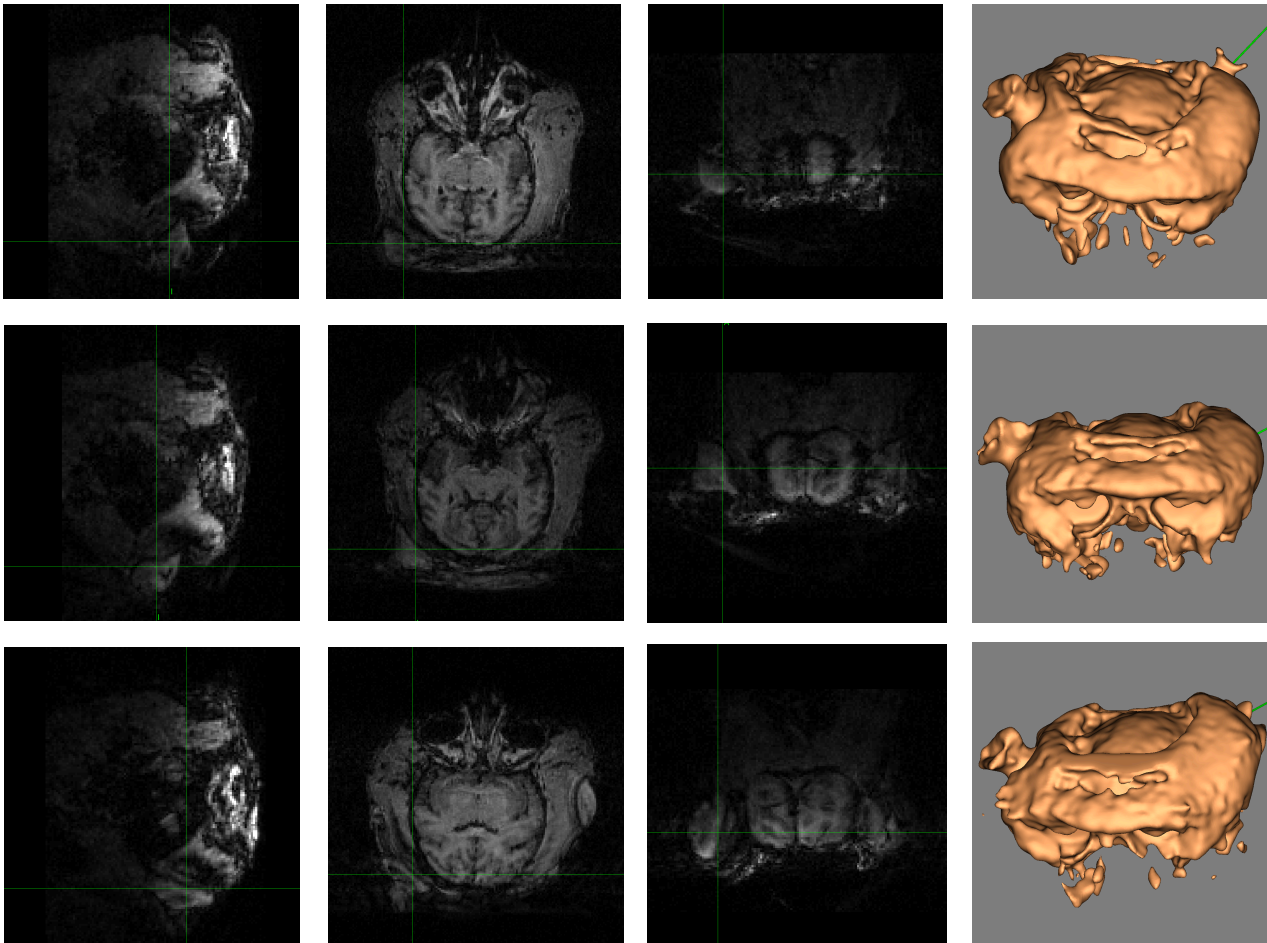

Anodal electrode (occipital)

