Arcuate Fasciculus



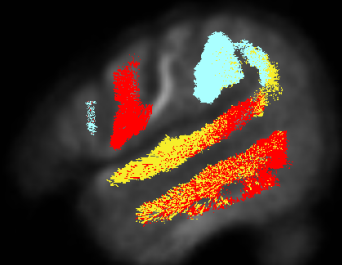

Superior Longitudinal Fasciculus II



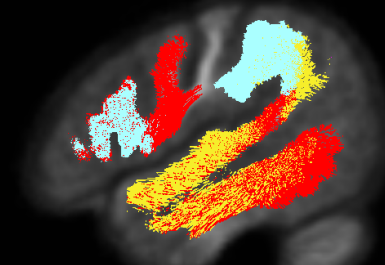

Superior Longitudinal Fasciculus III



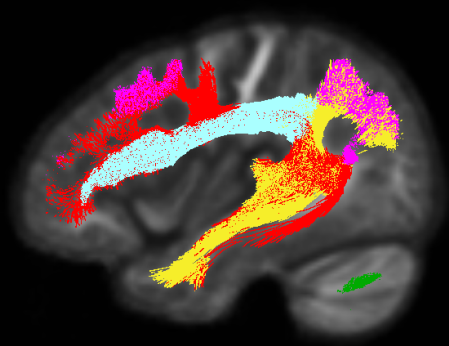

Middle Longitudinal Fasciculus



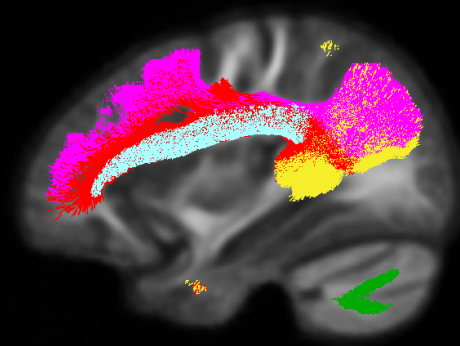

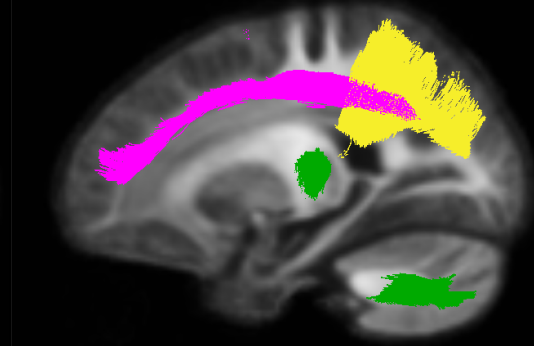

Superior Cerebellar Peduncle

